2022 MID-ATLANTIC CONFERENCE 10th annual current concepts in VASCULAR THERAPIES



Hilton Virginia Beach Oceanfront Virginia Beach, Virginia

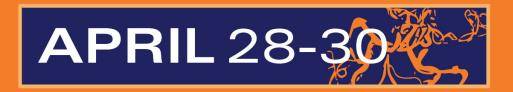

Sentara Vascular Specialists

2022 MID-ATLANTIC CONFERENCE 10th annual current concepts in VASCULAR THERAPIES



Alternative Endo Approach to Bypass

Samuel N. Steerman, MD, FACS, RPVI EVMS Assistant Professor of Surgery Sentara Vascular Specialists

Disclosures

- Becton Dickinson consultant and speaker
- Medtronic speaker
- This lecture involves an:
 - Investigational device. Limited by Federal (or United States) law to investigational use.



Outline

- Standard treatment for SFA disease
- Limitations of current treatment
- Introduction to the PQ Bypass
- Technique of PQ bypass
- Outcomes data
- Local experience



Type A lesions

Single stenosis ≤ 10 cm in length Single occlusion ≤ 5 cm in length

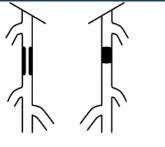

Type B lesions:

Multiple lesions (stenoses or occlusions), each ≤5 cm Single stenosis or occlusion ≤15 cm not involving the infrageniculate popliteal artery Single or multiple lesions in the absence of continuous tibial vessels to improve inflow for a distal bypass Heavily calcified occlusion ≤5 cm in length Single popliteal stenosis



Multiple stenoses or occlusions totaling >15 cm with or without heavy calcification Recurrent stenoses or occlusions that need treatment after two endovascular interventions



ELSEVIER

Chronic total occlusions of CFA or SFA (>20 cm, involving the popliteal artery) Chronic total occlusion of popliteal artery and proximal trifurcation vessels



A. Endovascular

B. Endovascular

C. Open Surgery Preferred

D. Open Surgery

ournal of Vascular Surgery 2007 45, S5-S67DOI: (10.1016/j.jvs.2006.12.037) opyright © 2007 The Society for Vascular Surgery <mark>Seems and Conditions</mark>

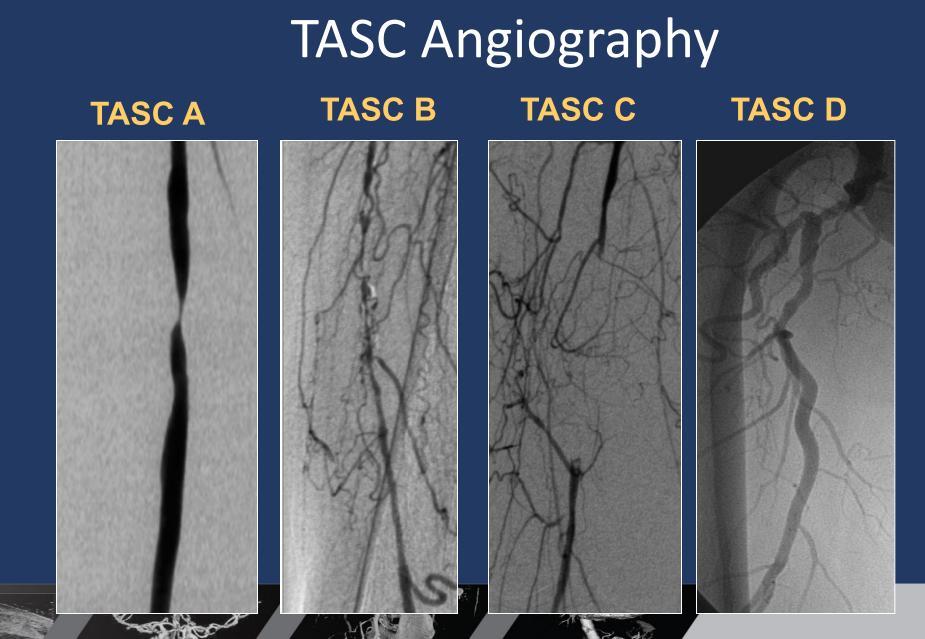

•Management of PAD-TransAtlantic Inter-Society Consensus (TASC) JVS 2000 31(1;2)

Endovascular SFA Treatment Options are varied

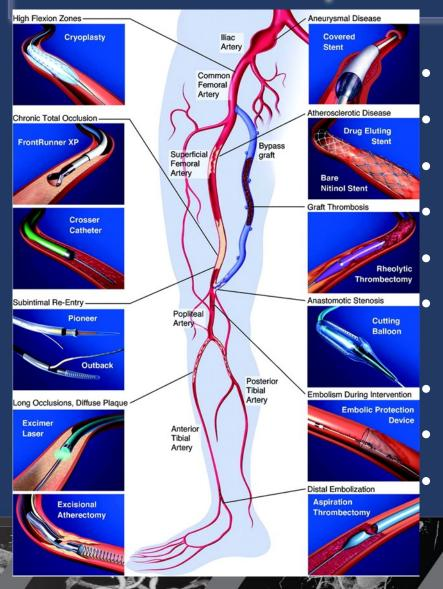

PTA (transluminal/cutting) Cryoplasty Stenting (bare, covered, DES) Laser Atherectomy **Mechanical Atherectomy** Pharmacomechanical Thrombectomy **Recanalization by CTO devices** Subintimal angioplasty Hybrid Surgical/Endovascular

> ason H. Rogers, and John R. Laird Circulation. 2007;116:2072-2085

The "internal bypass"

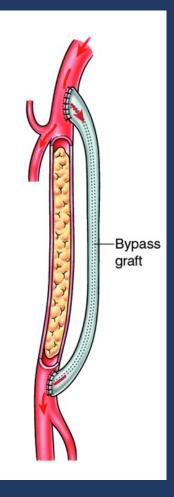

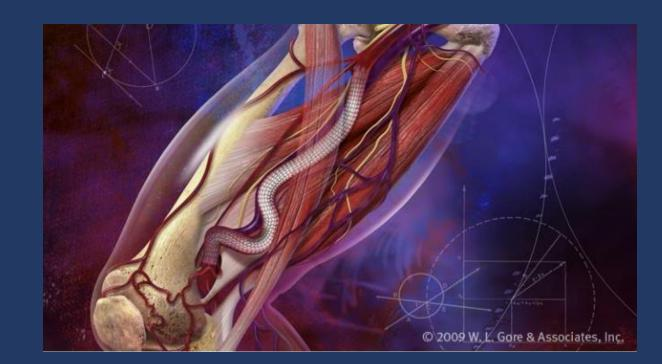



Surgical Bypass

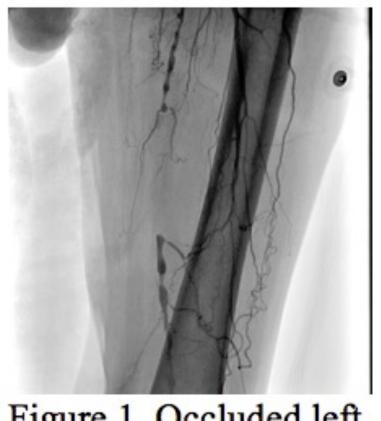

Figure 1. Occluded left superficial femoral artery

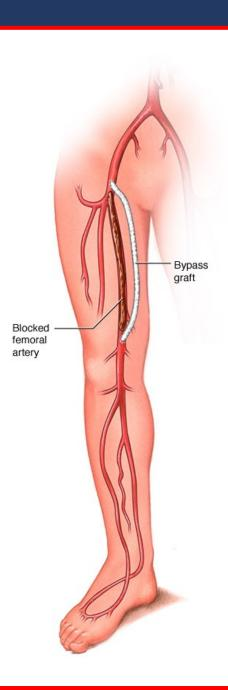



Comparison

<u>Endovascular</u>

- Local and sedation
- Outpatient
- Ambulate in 2 hrs
- Percutaneous
- Post-op wound care
 - Remove Band-Aid

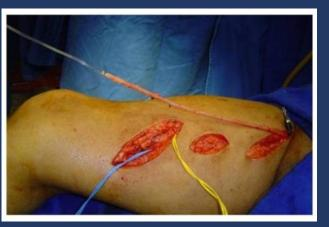

Open Surgery

- General Anesthesia
- ICU + Med/Surg = 3-6
- Ambulate with Physical Therapy

Patient recovery after infrainguinal bypass grafting for limb salvage JOURNAL OF VA

JOURNAL OF VASCULAR SURGERY February 1998

Alexander D. Nicoloff, MD, Lloyd M. Taylor, Jr., MD, Robert B. McLafferty, MD, Gregory L. Moneta, MD, and John M. Porter, MD, Portland, Ore.

- Retrospective review of 112 consecutive patients who underwent initial infrainguinal bypass surgery for limb salvage
- The ideal result
 - uncomplicated operation
 - elimination of ischemia
 - prompt wound healing
 - rapid return to premorbid functional status without recurrence or repeat surgery.

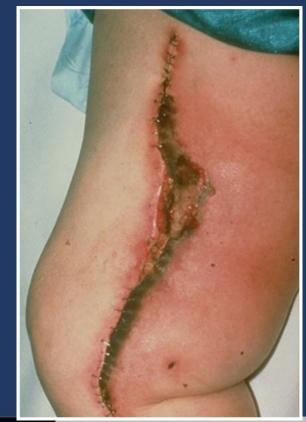

Ideal Results Following Bypass

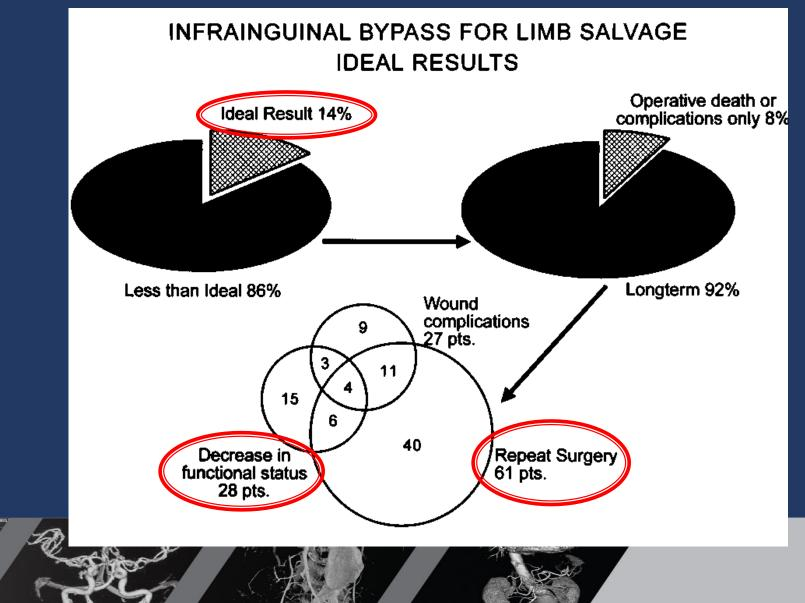

PQ BYPASS SYSTEM

TORUS Stent Graft System



TORUS Stent Graft

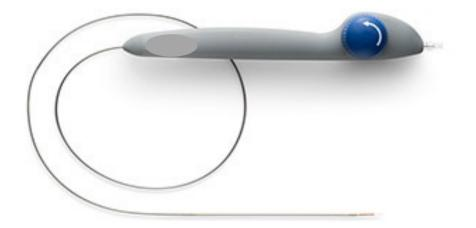

TORUS Stent Graft Delivery System

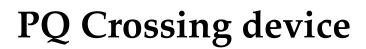



©2022 Endologix LLC. All rights reserved.

CAUTION - Investigational device. Limited by Federal (or United States) law to investigational use.

PQ CROSSING DEVICE

- Spring-loaded delivery tool
- 0.025" Nitinol Needle with 15 mm throw
- 8Fr compatible device with 135 cm working length
- Dual 0.014" guidewire ports
- Create anastomoses between artery and vein



CAUTION - Investigational device. Limited by Federal (or United States) law to investigational use.

TORUS STENT GRAFT SYSTEM



TORUS Stent Graft

- Self-expanding, flexible, composite structure comprised of a NiTi-wire frame encapsulated in an ePTFE film
- Available in 5.5 6.7 mm diameters and working lengths from 100 – 200 mm
- Synthetic conduit used to create a fullypercutaneous bypass

TORUS Stent Graft Delivery System

- 8Fr System
- Compatible with a 0.035" guidewire
- 135 cm working length

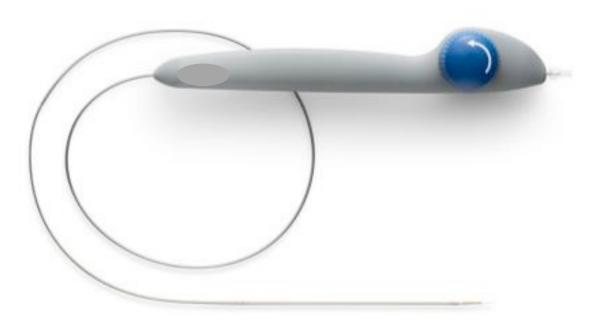

©2022 Endologix LLC. All rights reserved.

CAUTION - Investigational device. Limited by Federal (or United States) law to investigational use.



History of PQ Bypass

- Founders: J. Joye DO & R. Heuser MD
- Founded in 2009- Fogarty Institute for Innovation
- Percutaneous Bypass Proof of Concept Study: 2003-2012
- Pre-clinical Studies: 2012-2015
- N.Z. First in Man Study: 2014
- DETOUR1 CE Mark Study: 2015-2016- **82 pts.**
- TORUS 1 SFA study: Enrollment Complete- 61pts.
- Breakthrough Device Designation- Sept. 2020
- DETOUR 2 IDE Study: 2020- Enrollment Complete- 220 pts.
- Acquisition by Endologix 2021
- TORUS2 IDE Study: 2021- Enrollment Complete- 188 pts.



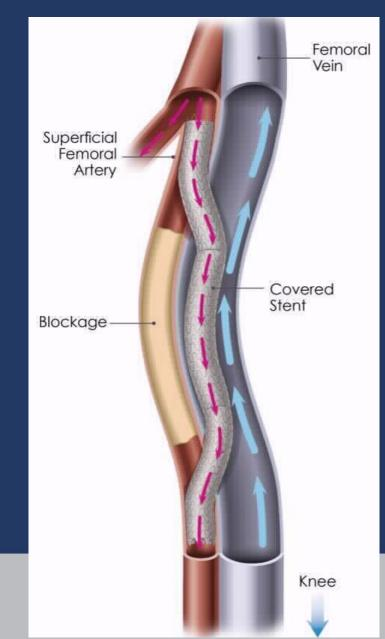

One-year results from the DETOUR I trial of the PQ Bypass DETOUR System for percutaneous femoropopliteal bypass

Dainis K. Krievins, MD, PhD,^a Grzegorz Halena, MD,^b Dierk Scheinert, MD,^c Janis Savlovskis, MD, PhD,^d Piotr Szopiński, MD, PhD,^e Albrecht Krämer, MD,^f Kenneth Ouriel, MD,^g Kasthuri Nair, BS,^g Andrew Holden, MBChB,^h and Andrej Schmidt, MD,^c Riga, Latvia; Gdansk and Warsaw, Poland; Leipzig, Germany; Santiago. Chile: New York. NY: and Auckland. New Zealand

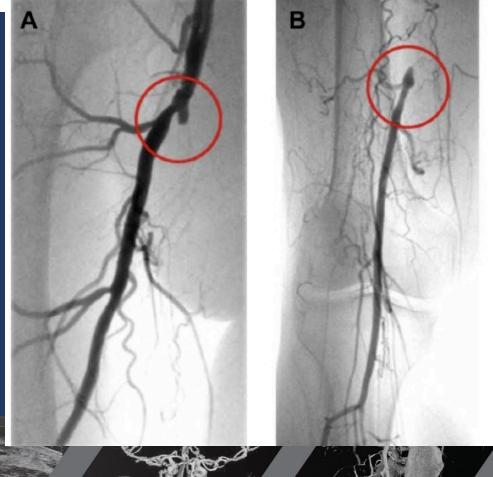

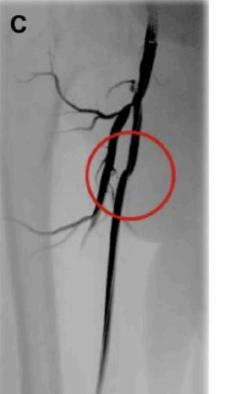

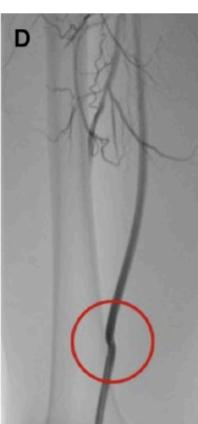

Check for updates

Krievins DK, Halena G, Scheinert D, Savennis J, Szopiński P, Krämer A, Ouriel K, Nair K, Holden A, Schmidt A. Oneyear results from the DETOUR I trial of the PQ Bypass DETOUR System for percutaneous femoropopliteal bypass. J Vasc Surg. 2020 Nov;72(5):1648-1658.e2. doi: 10.1016/j.jvs.2020.02.043. Epub 2020 Apr 8. PMID: 32276015.

Data – DETOUR 1

Clinical Investigation

Percutaneous Femoropopliteal Bypass: 2-Year Results of the DETOUR System

Journal of Endovascular Therapy I–I2 © The Author(s) 2021 Article reuse guidelines: sagepub.com/journals-permissions DOI: 10.1177/15266028211034862 www.jevt.org SAGE

JOURNAL OF

ISEVS

Grzegorz Halena, MD, PhD¹, Dainis K. Krievins, MD, PhD², Dierk Scheinert, MD³, Janis Savlovskis, MD, PhD¹, Piotr Szopiński, MD, PhD⁴, Albrecht Krämer, MD⁵, Kenneth Ouriel, MD, MBA⁶, Andrej Schmidt, MD³, Michal Zdunek, MD¹, and Sean P. Lyden, MD⁷

- 82 limbs
- 8 investigational sites in Poland, Germany, Latvia, Italy, Chile, and New Zealand
- 96% technical success rate of the procedure

cheinert D, Savlovskis J, Szopiński P, Krämer A, Ouriel K, Schmidt A, outaneous Femoropopliteal Bypass: 2-Year Results of the DETOUR r. 2022 Feb;29(1):84-95. doi: 10.1177/15266028211034862. Epub 2021

DETOUR 1: results

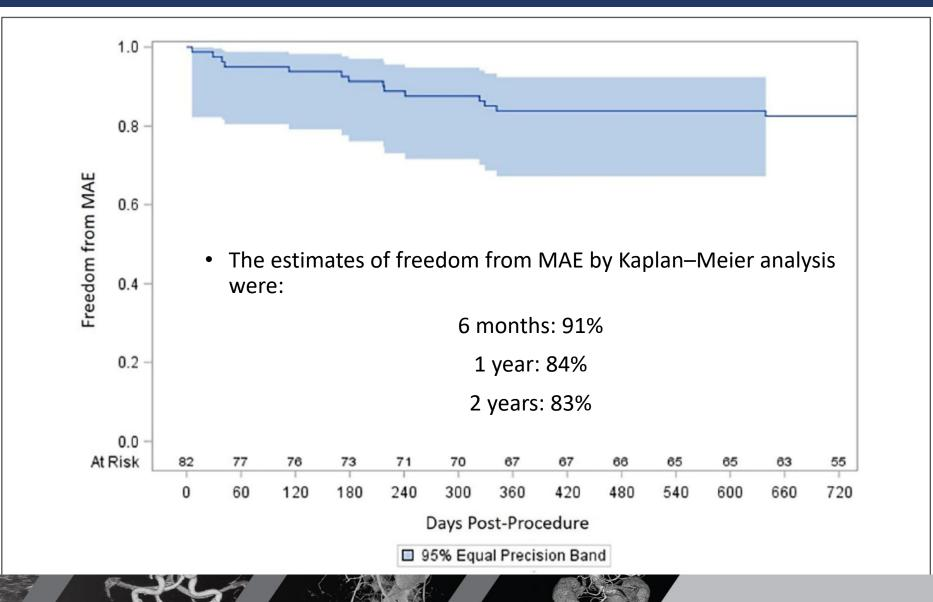

Table 2. Safety Outcomes.

	I-Month (%)	6-Month (%)	I-Year (%)	2-Year (%)
Major adverse events	2/81 (2.5)	7/81 (8.6)	13/80 (16.3)	14/78 (17.9)
Death	0/81 (0.0)	1/80 (1.3)	1/79 (1.3)	3/72 (4.2)
CD-TVR	2/81 (2.5)	6/80 (7.5)	12/79 (15.2)	12/76 (15.8)
Target limb amputation	0/81 (0.0)	0/80 (0.0)	0/79 (0.0)	1/73 (1.4)
Major adverse vascular events	4/81 (4.9)	9/80 (11.3)	14/79 (17.7)	15/76 (19.7)
Stent thrombosis	3/81 (3.7)	8/80 (10.0)	13/79 (16.5)	14/76 (18.4)
Clinically apparent distal embolization	0/81 (0.0)	0/80 (0.0)	0/79 (0.0)	1/73 (1.4)
Procedure related arterial rupture	0/81 (0.0)	0/80 (0.0)	0/79 (0.0)	0/72 (0.0)
Acute limb ischemia	0/81 (0.0)	0/80 (0.0)	0/79 (0.0)	0/72 (0.0)
Bleeding event requiring transfusion	1/81 (1.2)	1/80 (1.3)	1/79 (1.3)	1/72 (1.4)
Deep vein thrombosis in target limb	1/81 (1.2)	2/80 (2.5)	2/79 (2.5)	2/72 (2.8)
Venous clinical severity score	1.1±1.6	0.8±1.2	0.8±1.4	0.7±1.0
Villalta scale	0.4±0.9	0.5±1.0	0.5±1.1	0.4±0.9
Stent fracture	0/81 (0.0)	0/80 (0.0)	0/79 (0.0)	0/72 (0.0)



DETOUR 1: patency

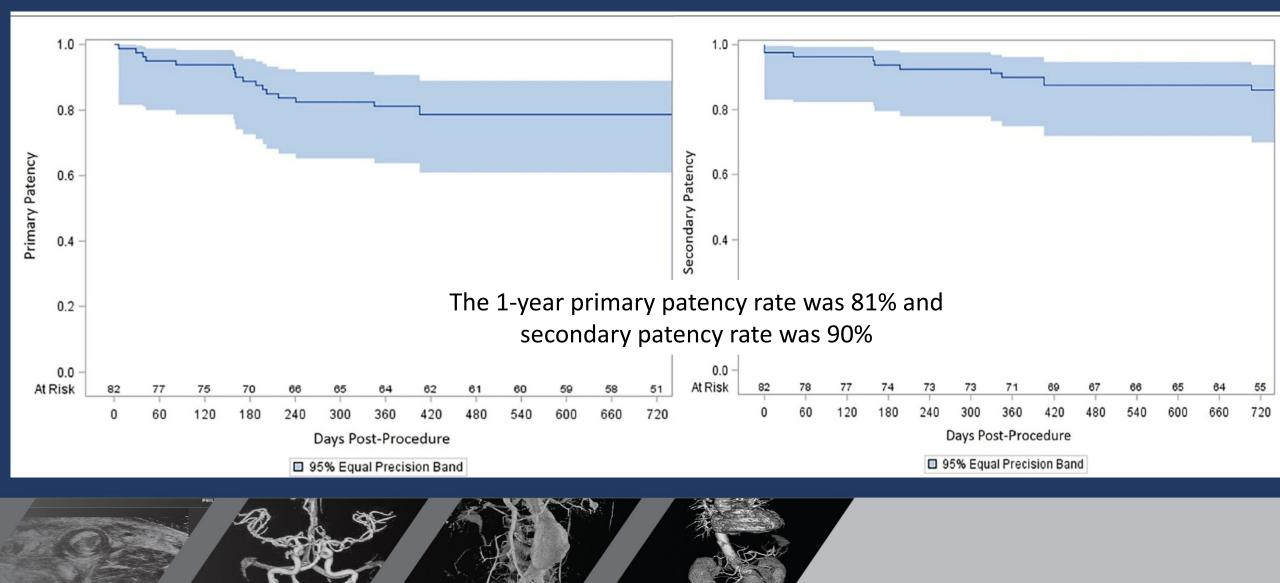

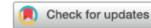

Venous outcomes at 1 year after using the femoral vein as a conduit for passage of percutaneous femoropopliteal bypass

Peter A. Schneider, MD,^a Dainis K. Krievins, MD, PhD,^b Grzegorz Halena, MD,^c Andrej Schmidt, MD,^d Sean Lyden, MD,^e Victoria Lee, MD,^f Minyi Hu, PhD,^f and Mark Adelman, MD,^f San Francisco, Calif; Riga, Latvia; Gdansk, Poland; Leipzig, Germany; Cleveland, Ohio; and New York, NY

Cdansk, Poland; Leipzig, Cermany; Cleveland, Ohio; and New York, NY

- ארנוסוום בפני, אים, אונוסוום בפני, אים, יאוווואו רום, רוום, מתם אומוג אמפוורומרו, אים, *כמה רומהכונכ*ס, כמווו; או*פ*ט, נמנאים

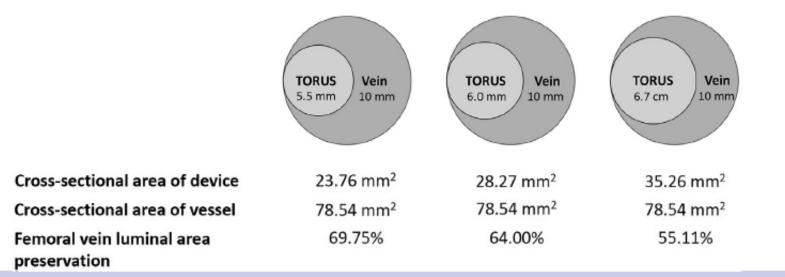

Fig 1. Calculation example of luminal preservation. Venous luminal preservation remained even with the placement of the largest TORUS stent grafts.

DETOUR 1 – venous outcomes

- 2 patients (2.4%) developed ipsilateral symptomatic deep vein thrombosis) through 1 year of follow-up
- A duplicate femoral vein was present in 20.7% of cases. The majority of patients (86.8%) had a femoral vein luminal area preservation of 55%
- Thirty-two patients experienced an increase in the vein diameter over time after the procedure, but this pattern of venous remodeling was not uniform
- The overall VCSS and Villata scores did not change during follow-up



The Detour Endovascular Technique for Long OcclUsive Fem-pop Revascularization - 2 DETOUR II Clinical trial

- Prospective, single-arm, multi-center, international, non-randomized, safety and effectiveness clinical investigation of the PQ Bypass system
- symptomatic femoropopliteal chronic total occlusions ≥ 20 cm (TASC D)
- 202 participants at 36 sites in USA and Europe
- Enrollment completed Oct 2020



DETOUR® System Building the Body of Clinical Evidence

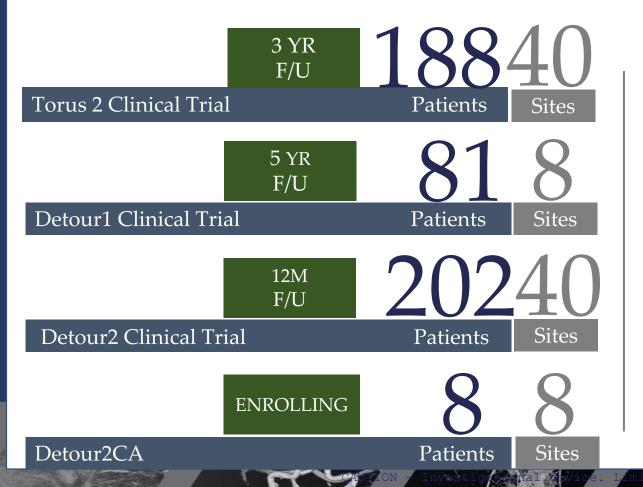

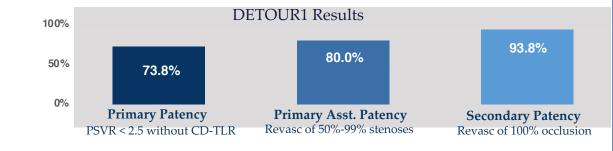

United States) law to investigational use.

Conclusions

- PQ bypass has been safety performed with acceptable outcomes in early trials
- More data is needed for wider adoption
- PQ bypass adds an additional tool for lower extremity revascularization in the comprehensive care of patients with peripheral artery disease

